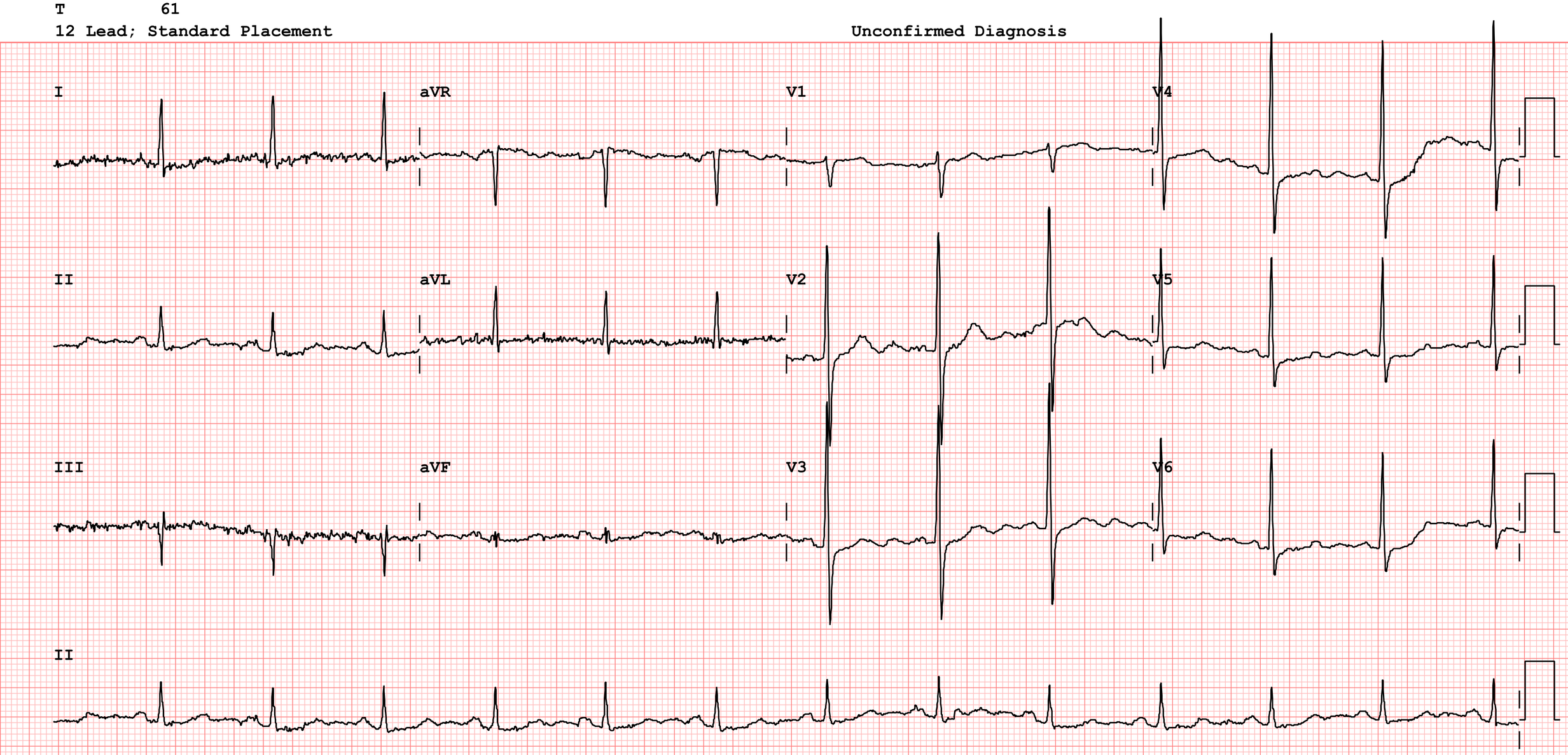
BUDDE SHANKARAIAH 02/10/2020 11:58:20

76 Years Male SRINIVASA HEART CENTRE,HNK,WGL.

Rate	79	. SINUS RHYTHM	normal P axis, V-rate 50- 99
RR	759	. BORDERLINE INTRAVENTRICULAR CONDUCTION DELAY	QRSd >112mS
PR	166	. ABNORMAL R-WAVE PROGRESSION, EARLY TRANSITION	QRS area>0 in V2
QRSD	113	. BORDERLINE T WAVE ABNORMALITIES	T/QRS ratio < 1/20 or flat T
QT	400		
QTcB	459		
QTcF	439		
--AXIS--			
P	53		
QRS	9		
T	61		

- BORDERLINE ECG -

12 Lead; Standard Placement Unconfirmed Diagnosis



Device: Speed: 25 mm/sec Limb: 10 mm/mV Chest: 10.0 mm/mV F 60~ 0.15-150 Hz 100B CL P?